



MP Debray

Femme, 44 ans.

Radiographie de médecine du travail
Fumeuse

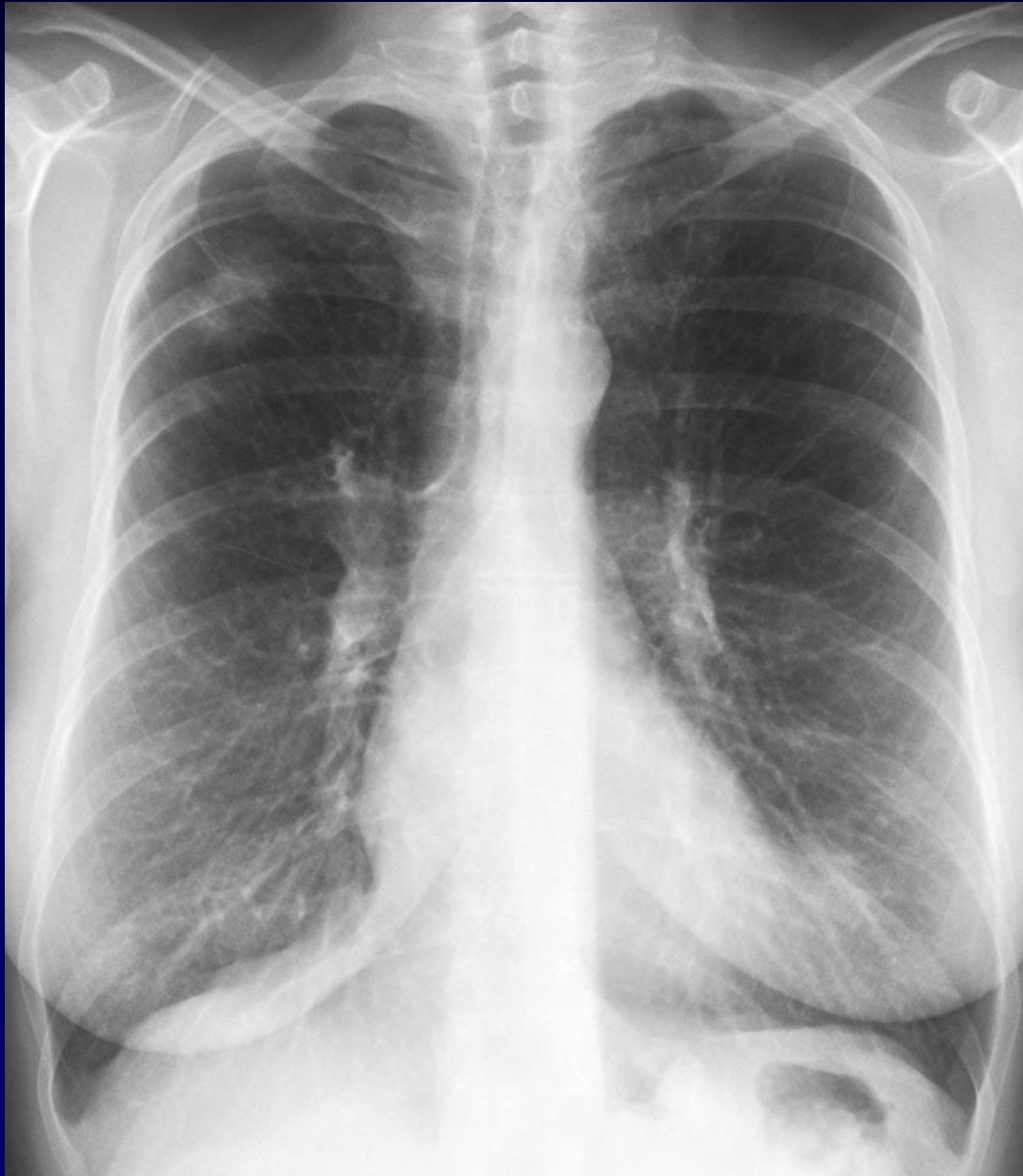

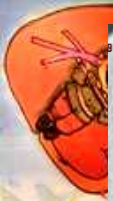

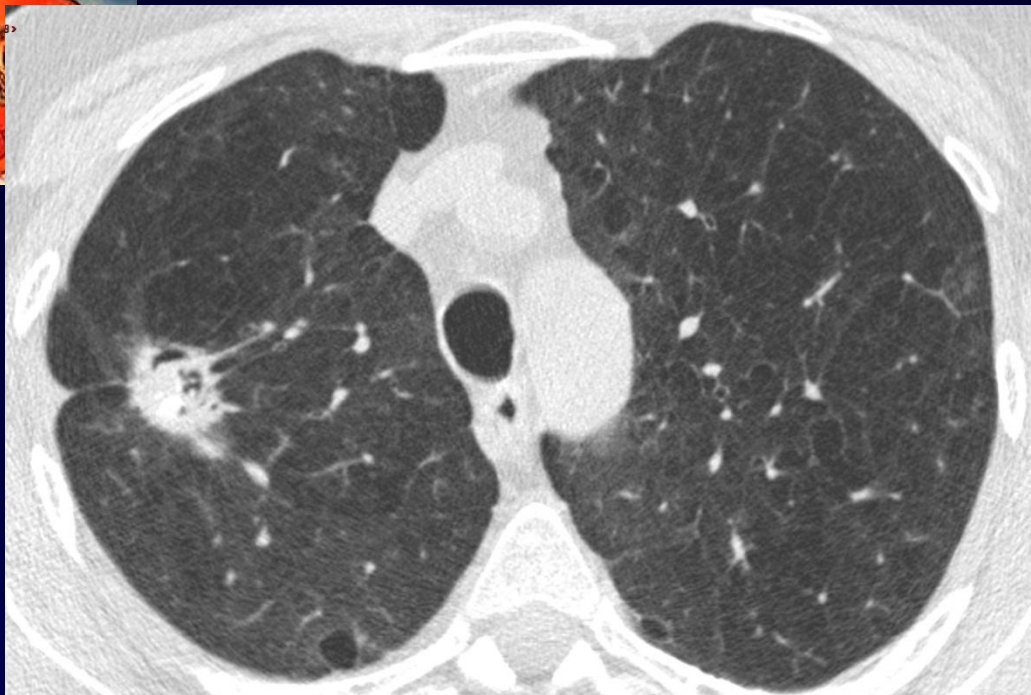

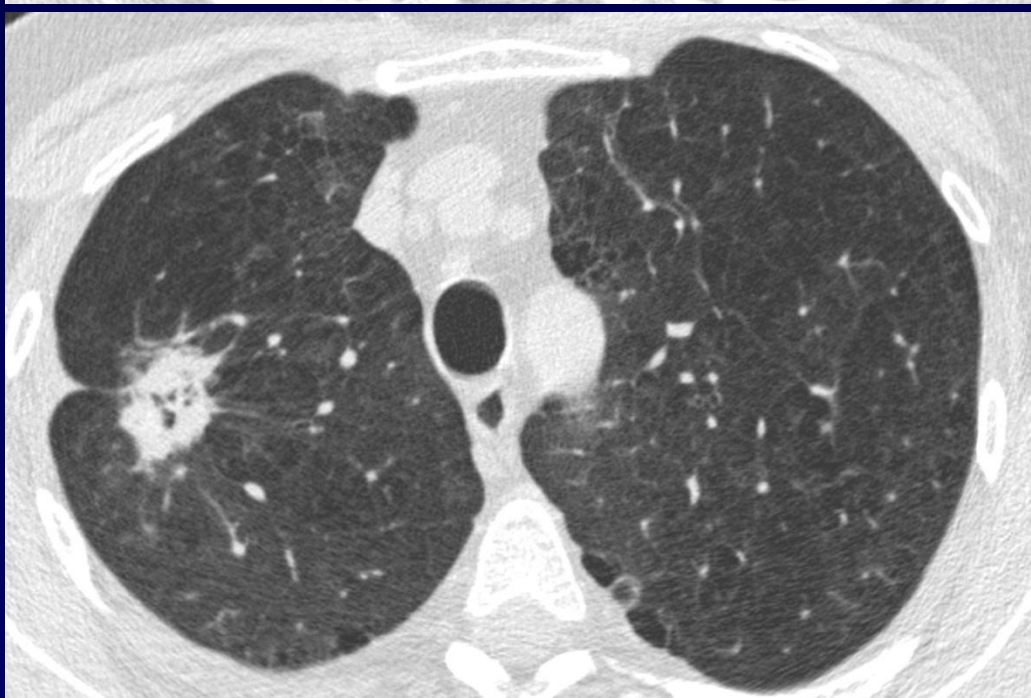

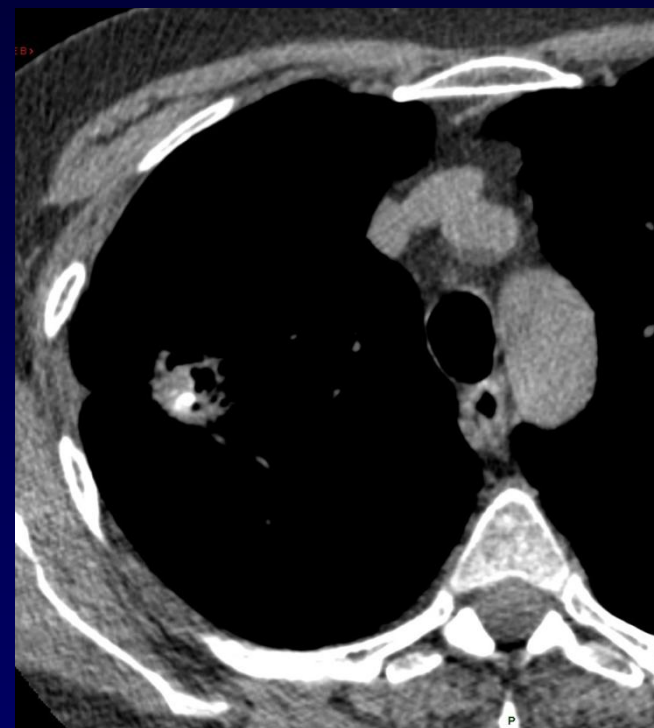

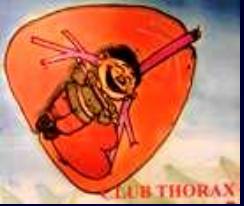

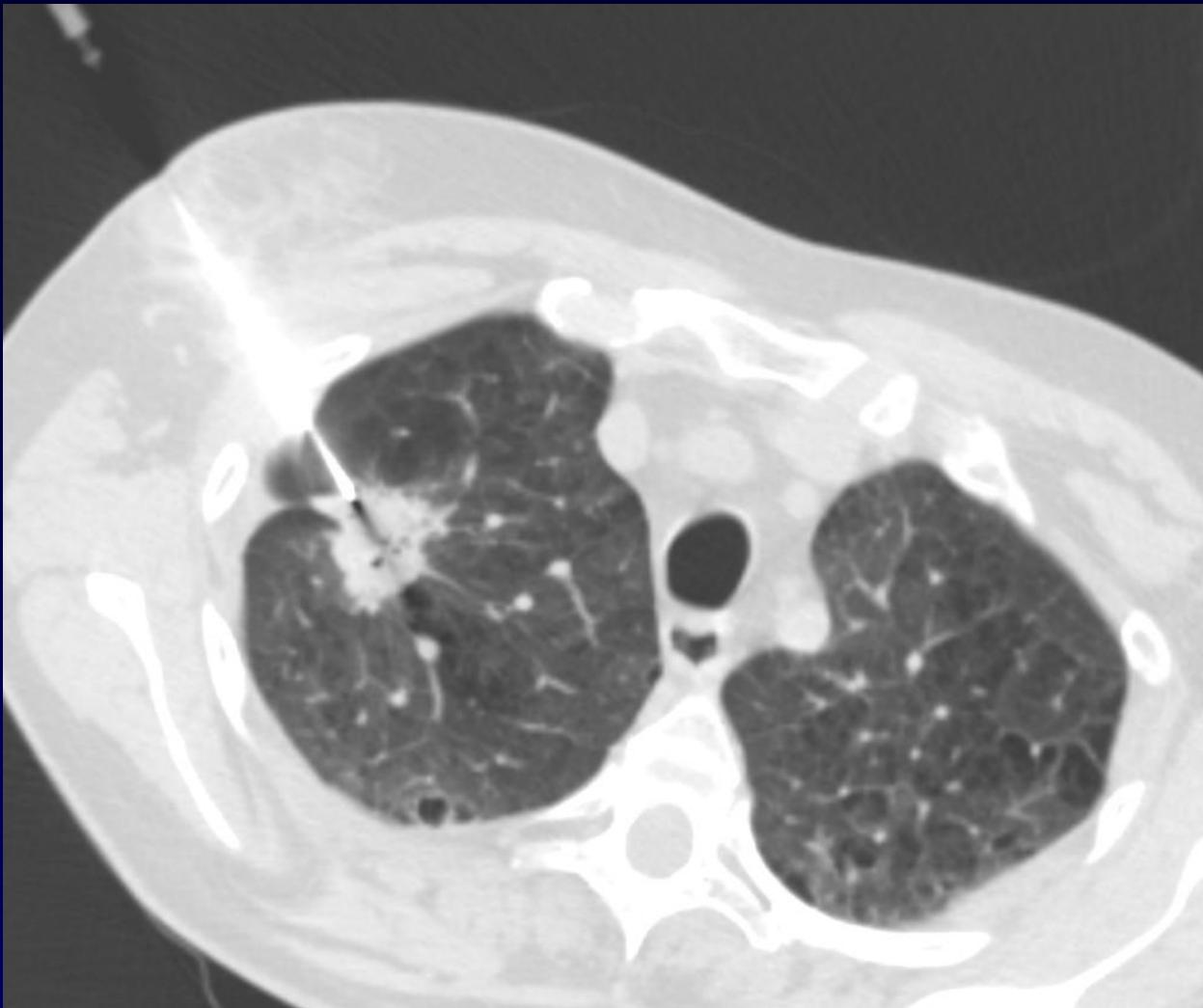

adénocarcinome TTF1+







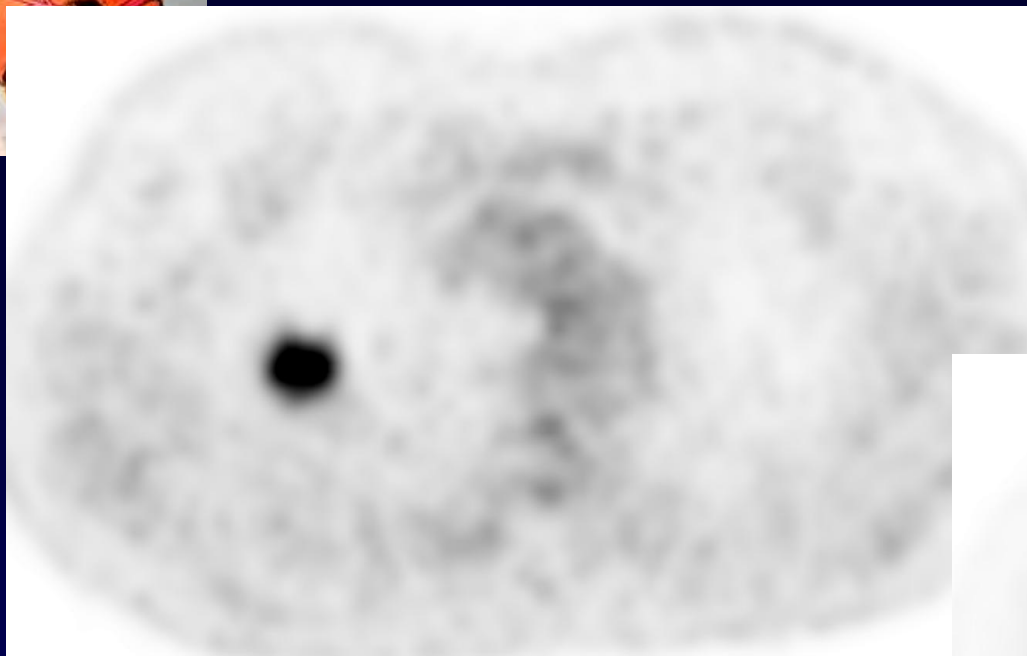

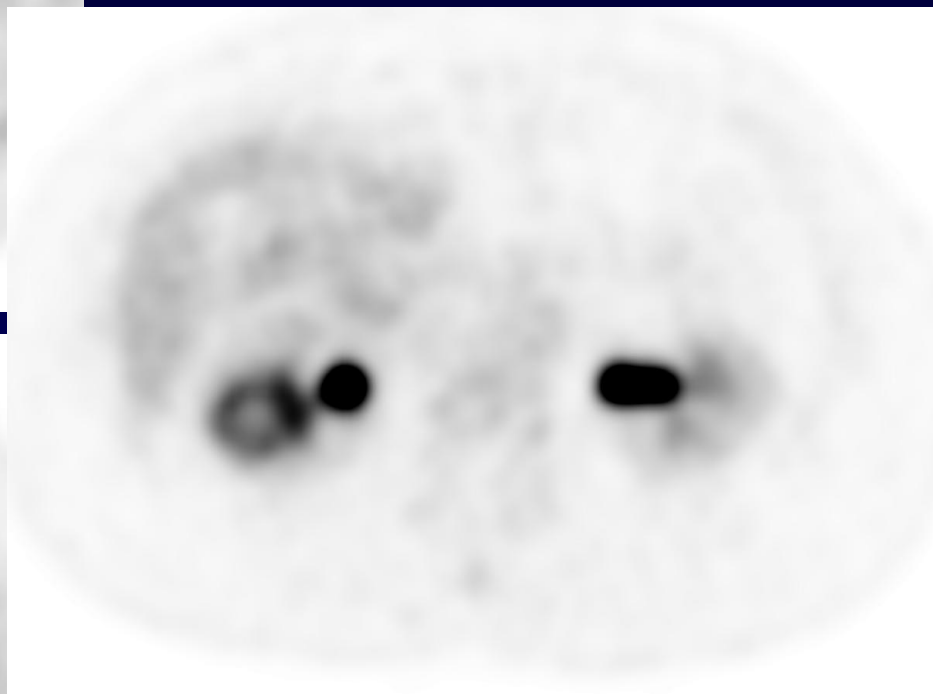

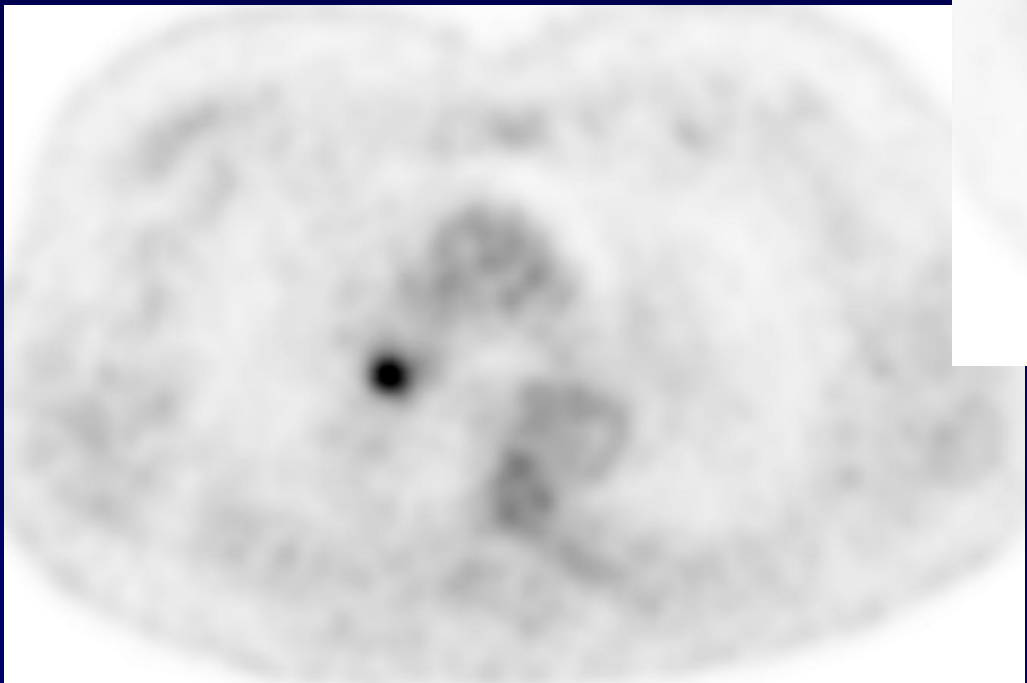

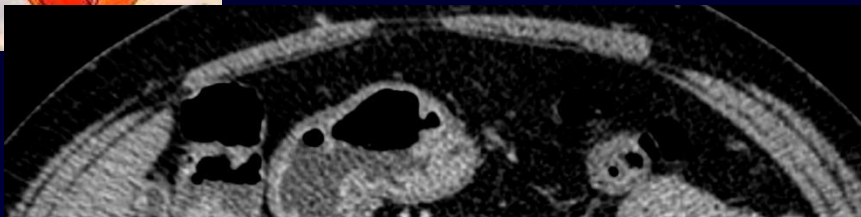

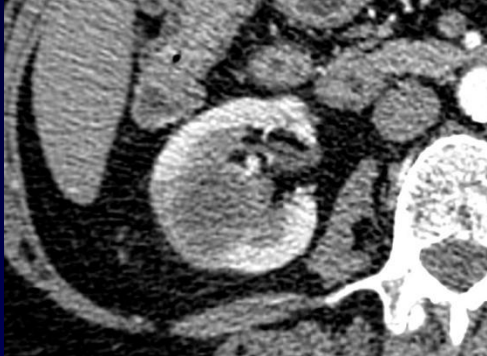

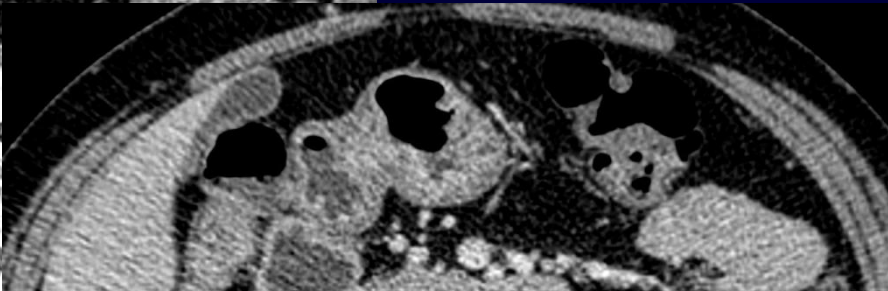

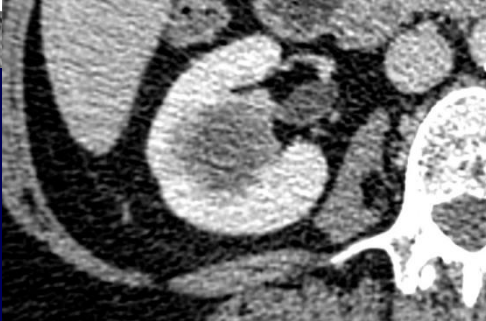

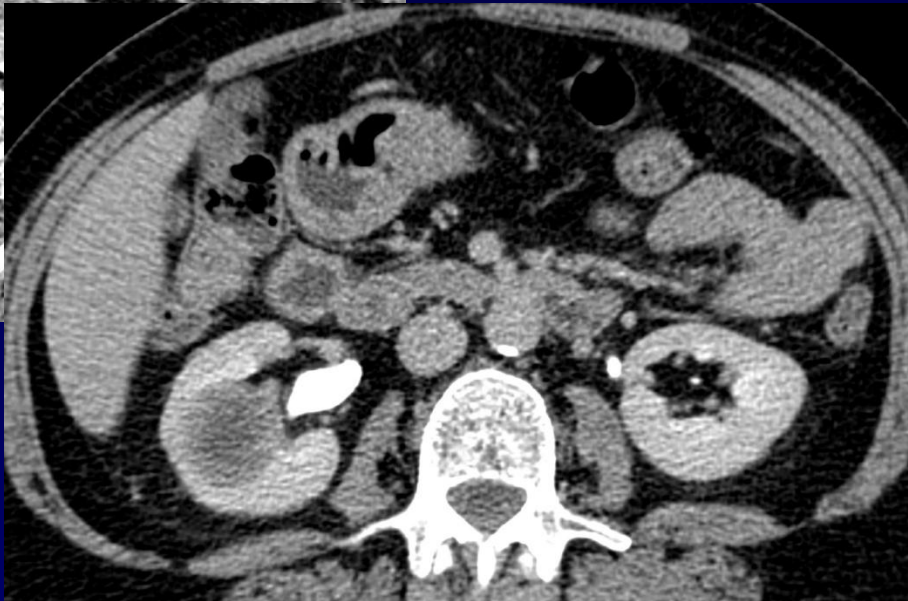

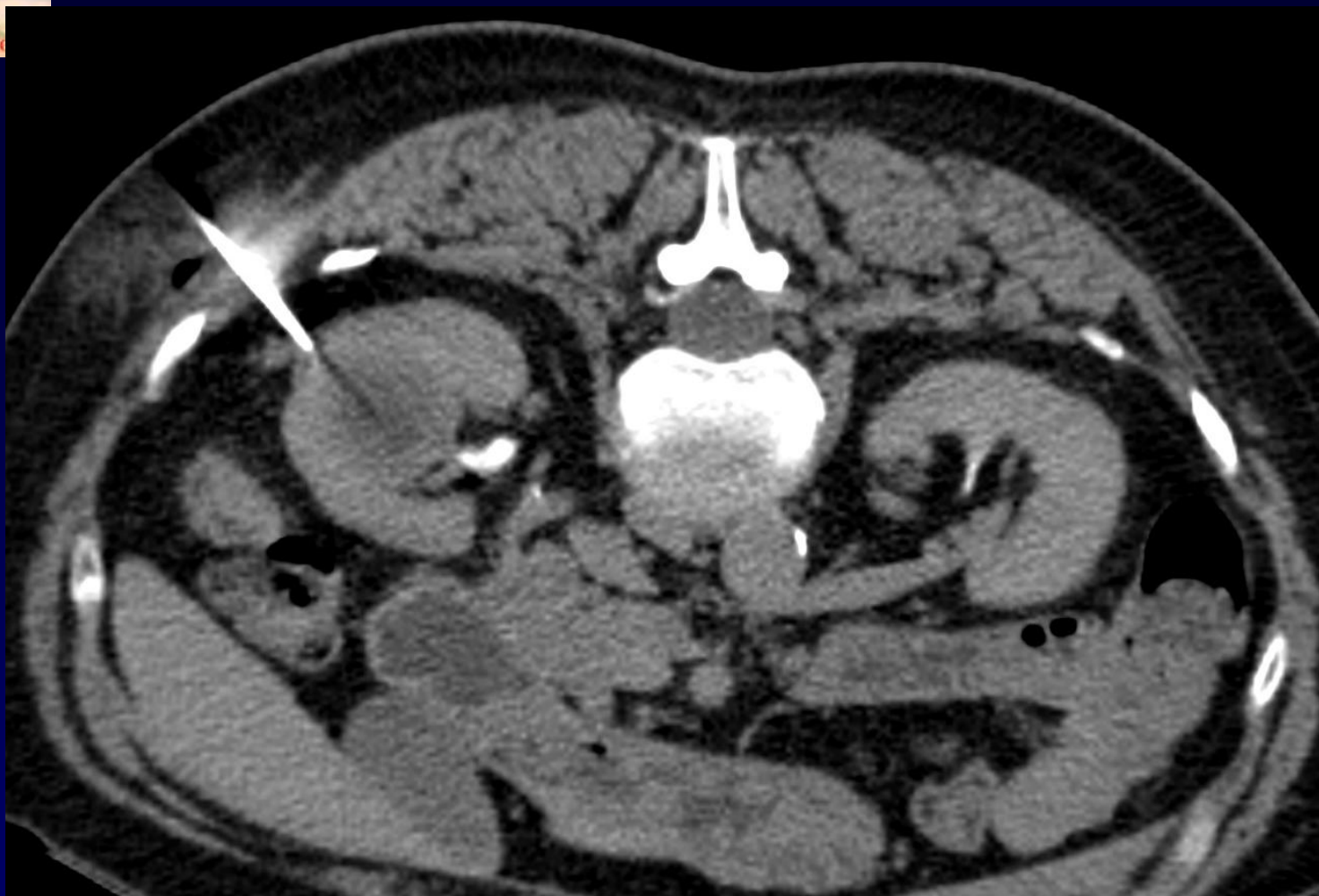

adénocarcinome TTF1+



Diagnostic ?



Diagnostic

Adénocarcinome bronchique

Métastase rénale unique de découverte synchrone



Evolution

Lobectomie supérieure droite (pT2N1M1)
Néphrectomie droite
Chimio adjuvante